

J-GIRON – P -FAJADET

H, 53ans

Fibrose rétropéritonéale traitée (corticoïdes)

Apparition anomalies thoraciques sur TDM de contrôle

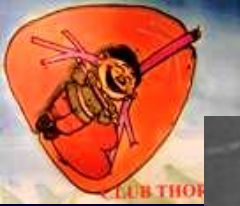

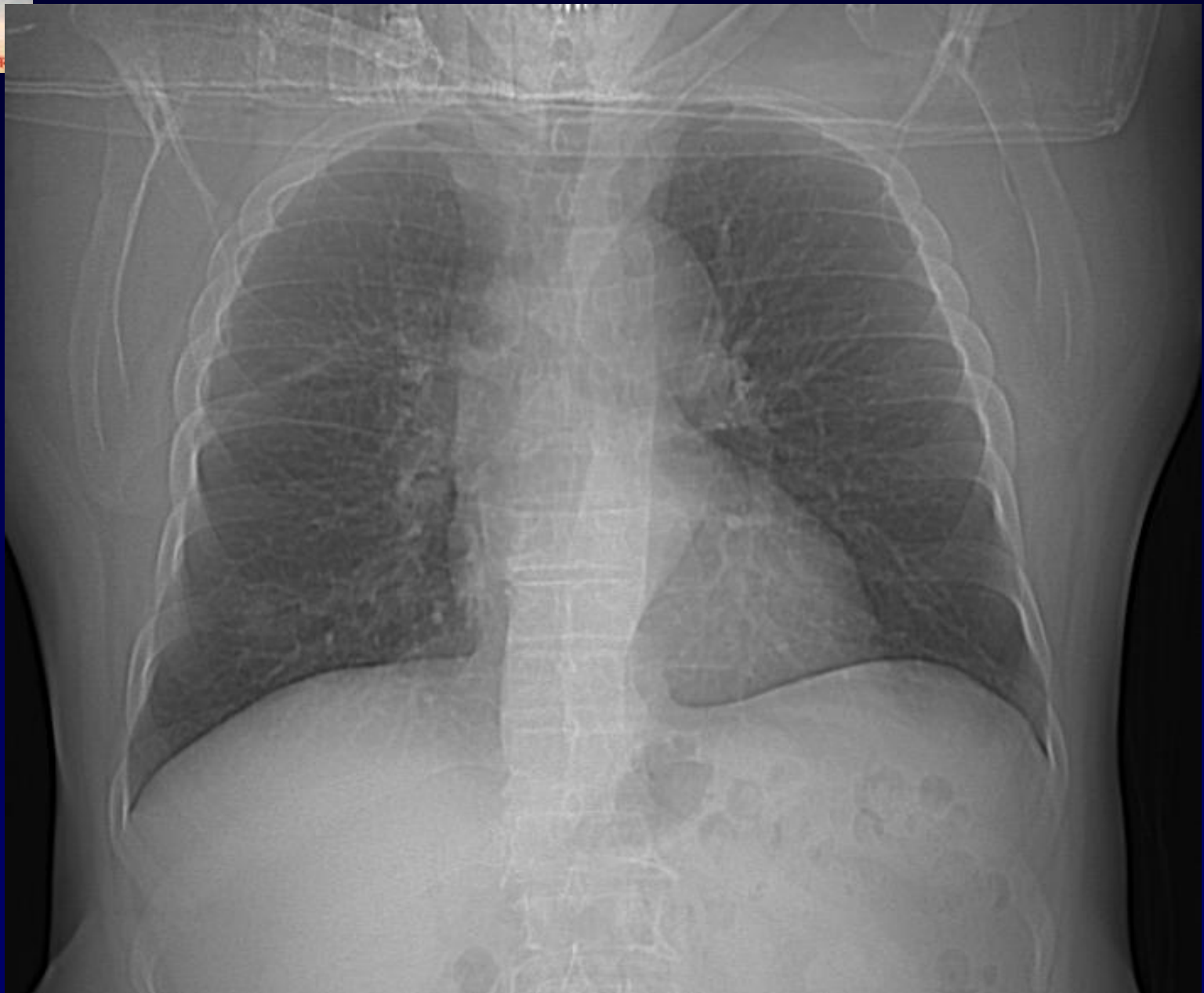

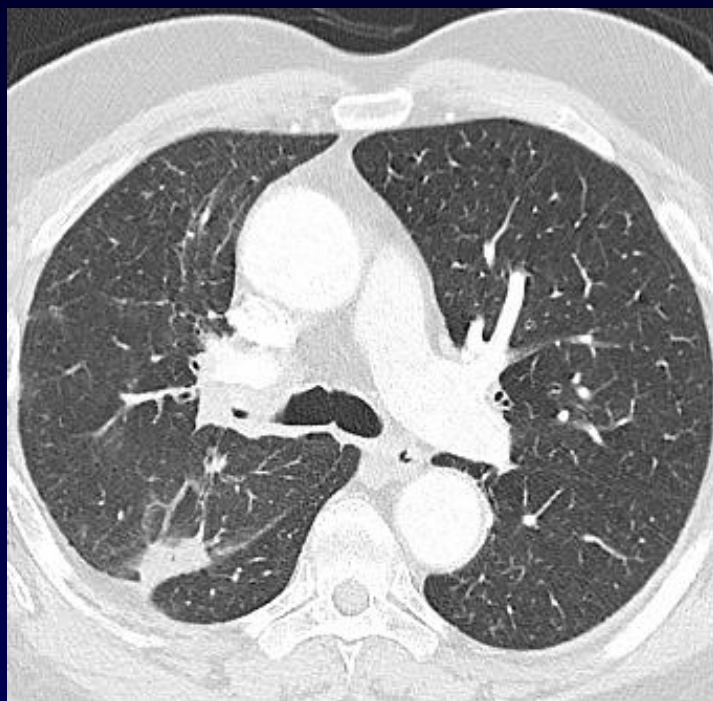

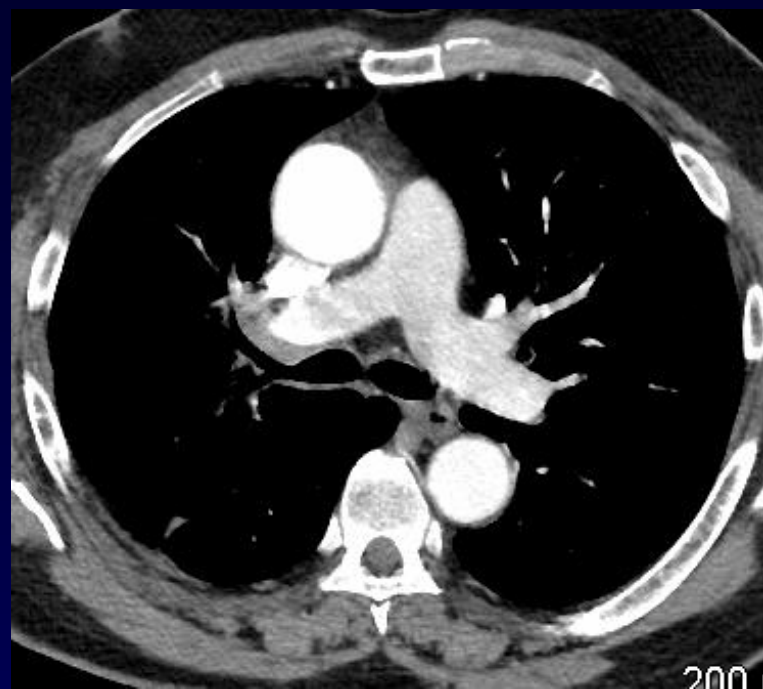

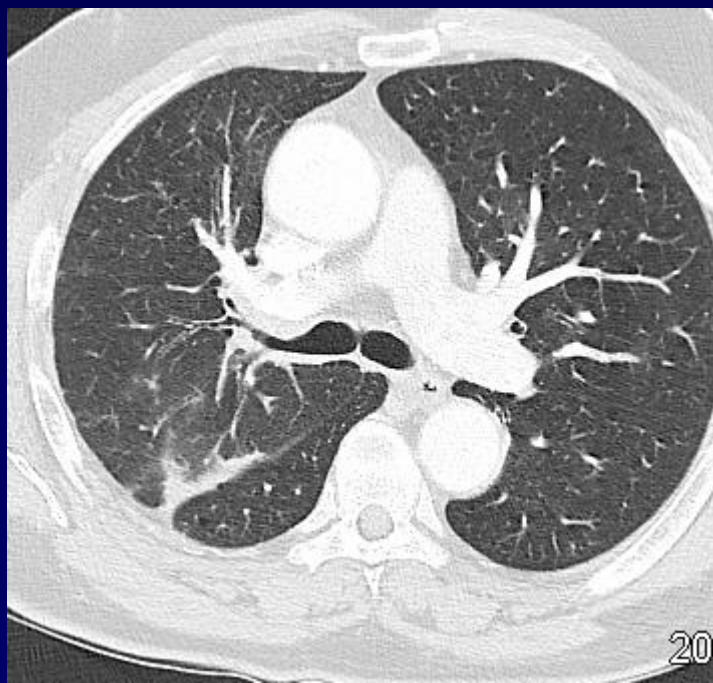

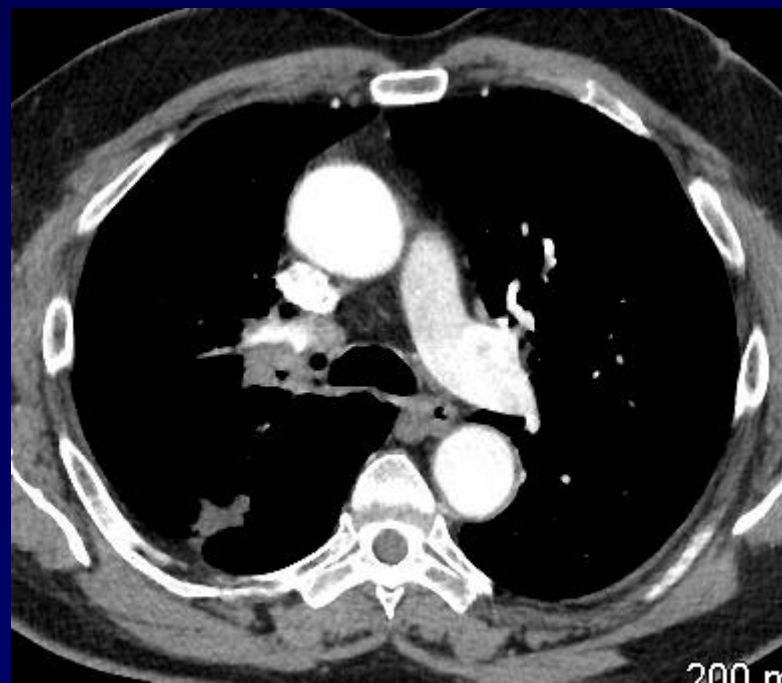

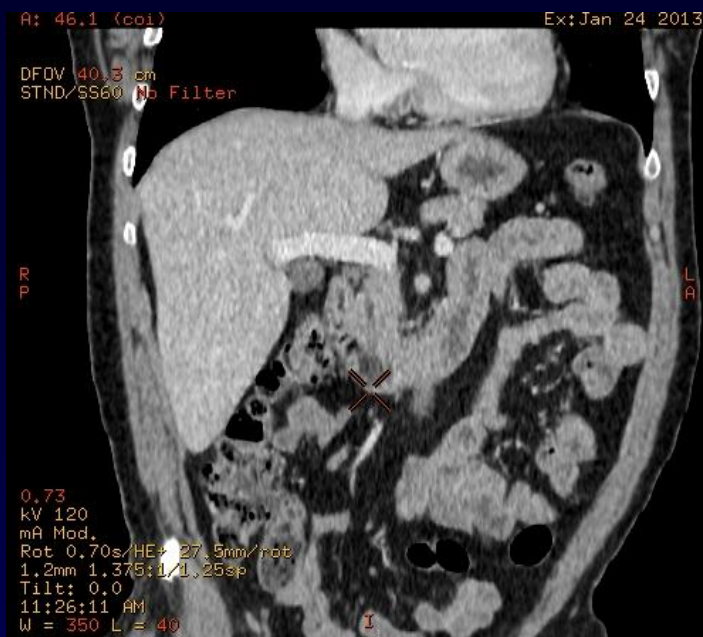

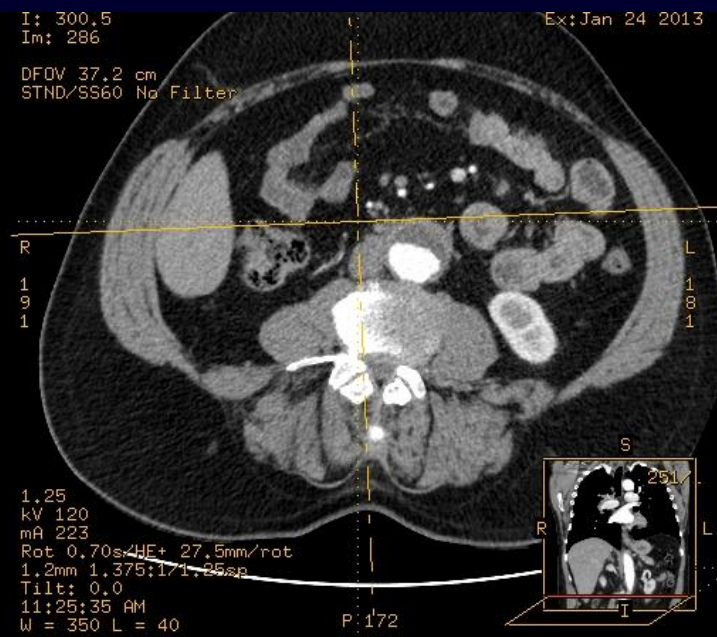

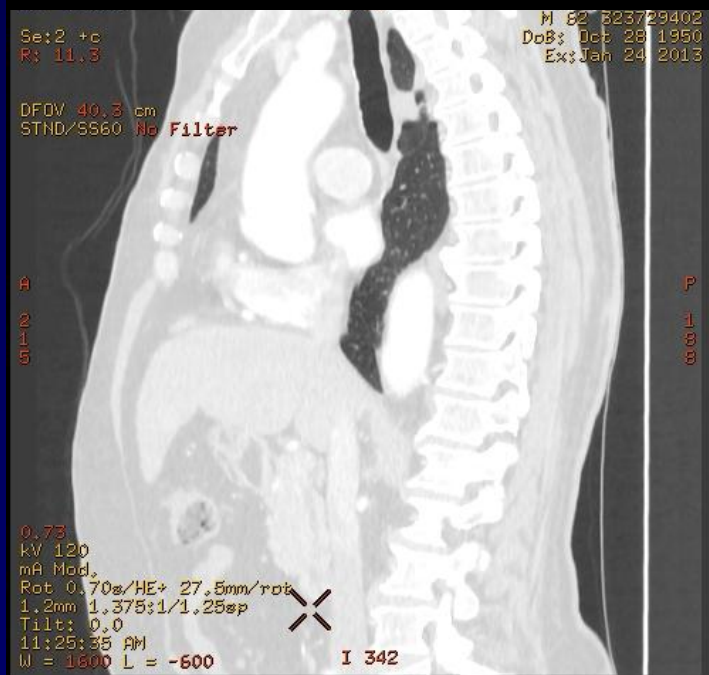

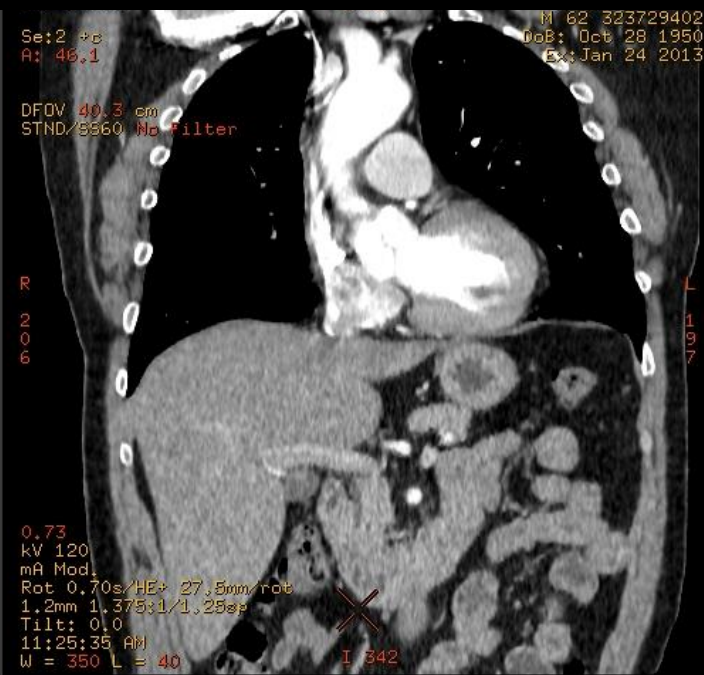

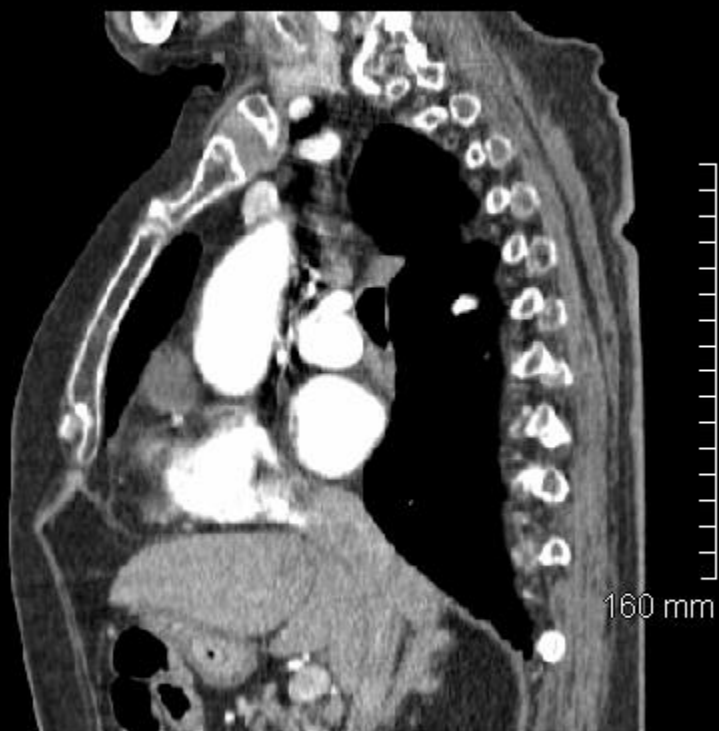

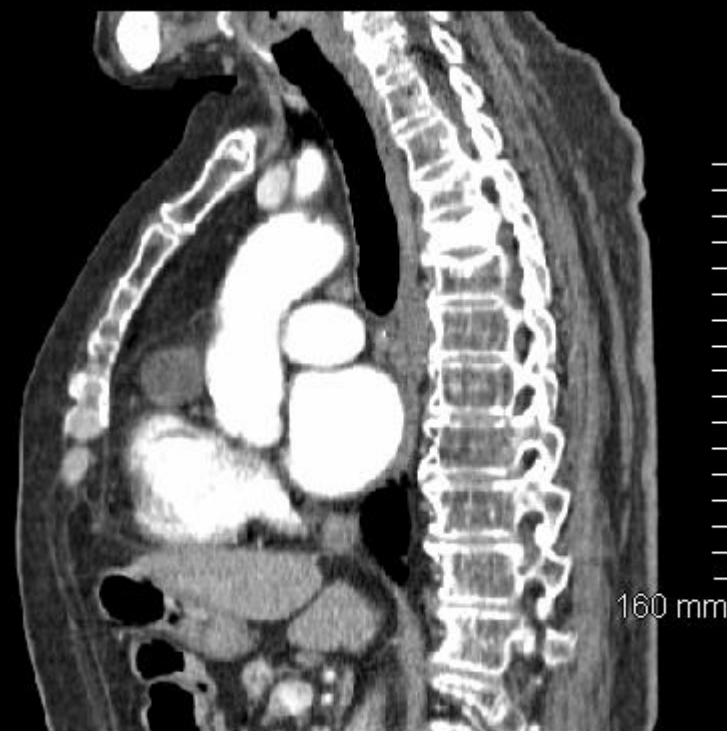

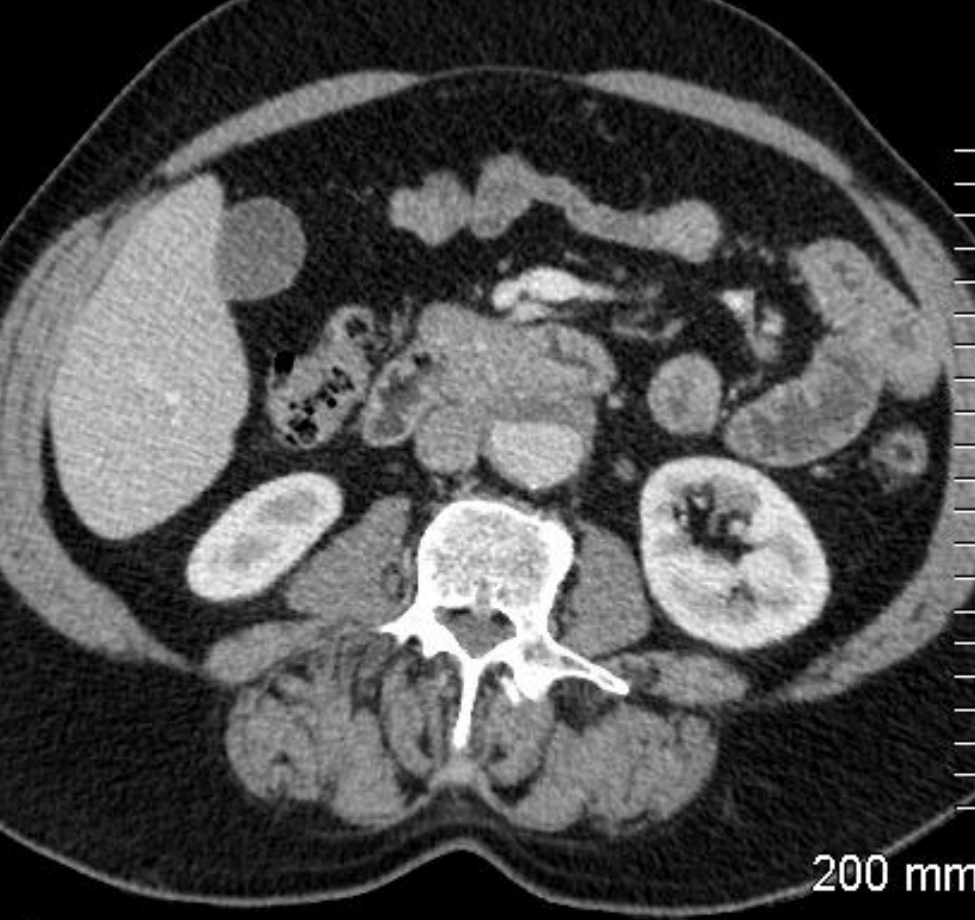

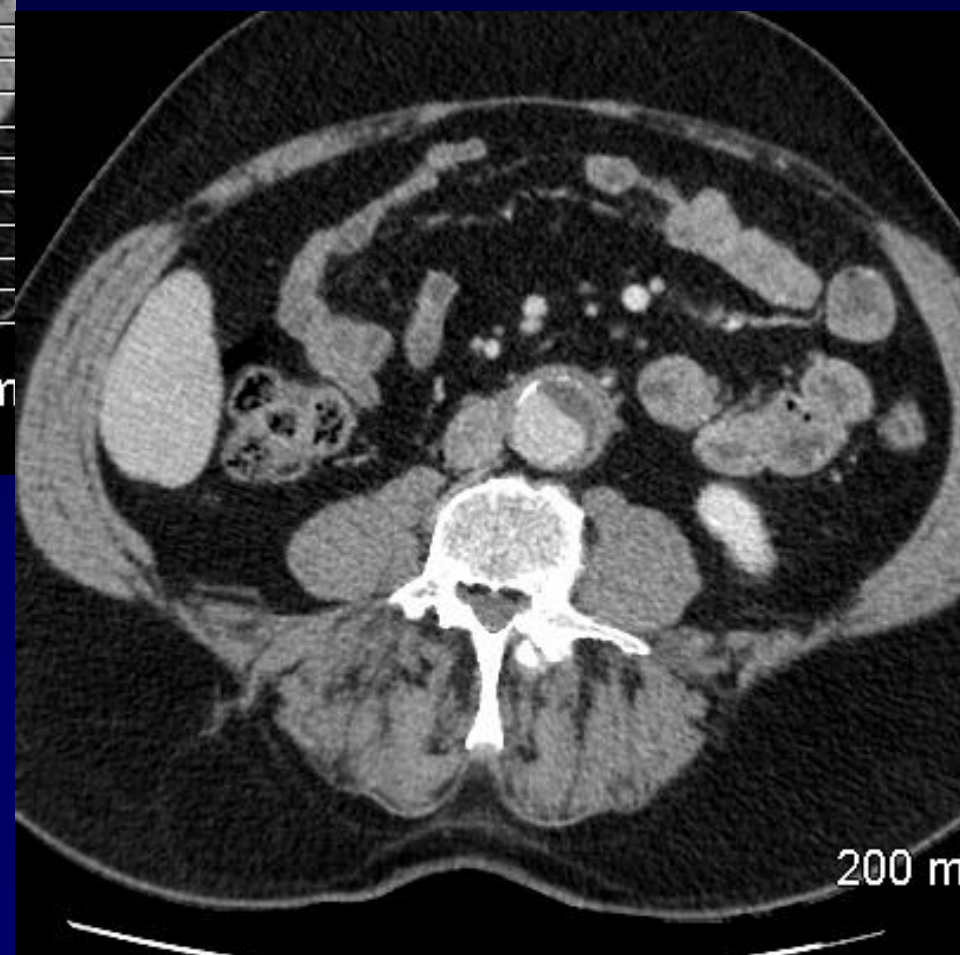

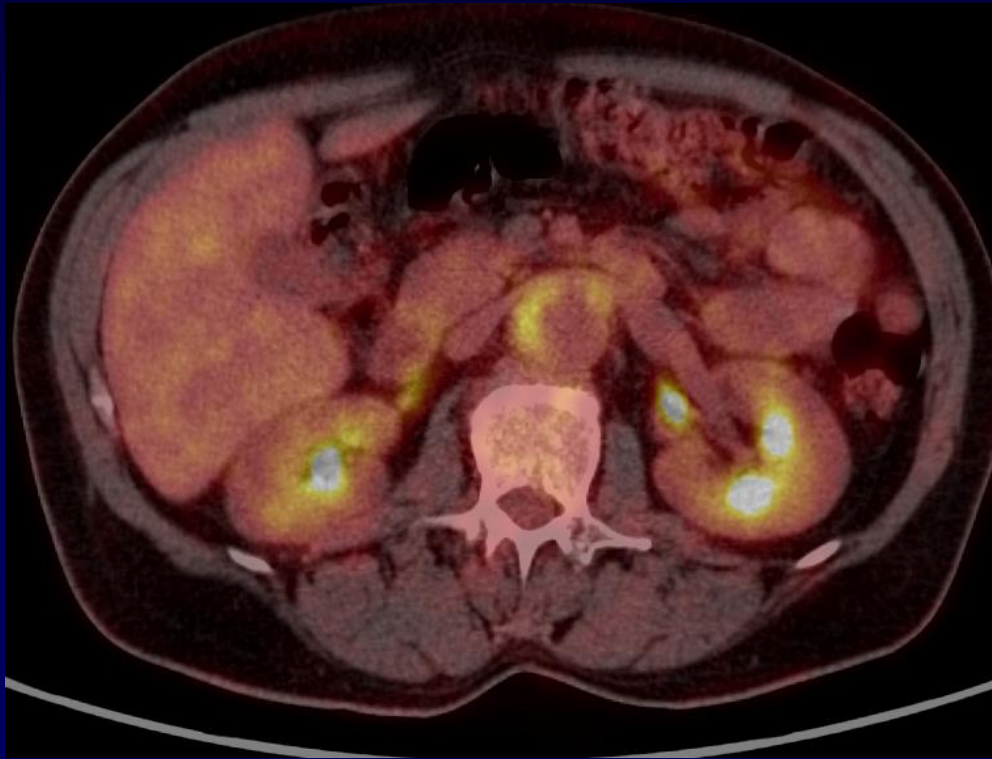

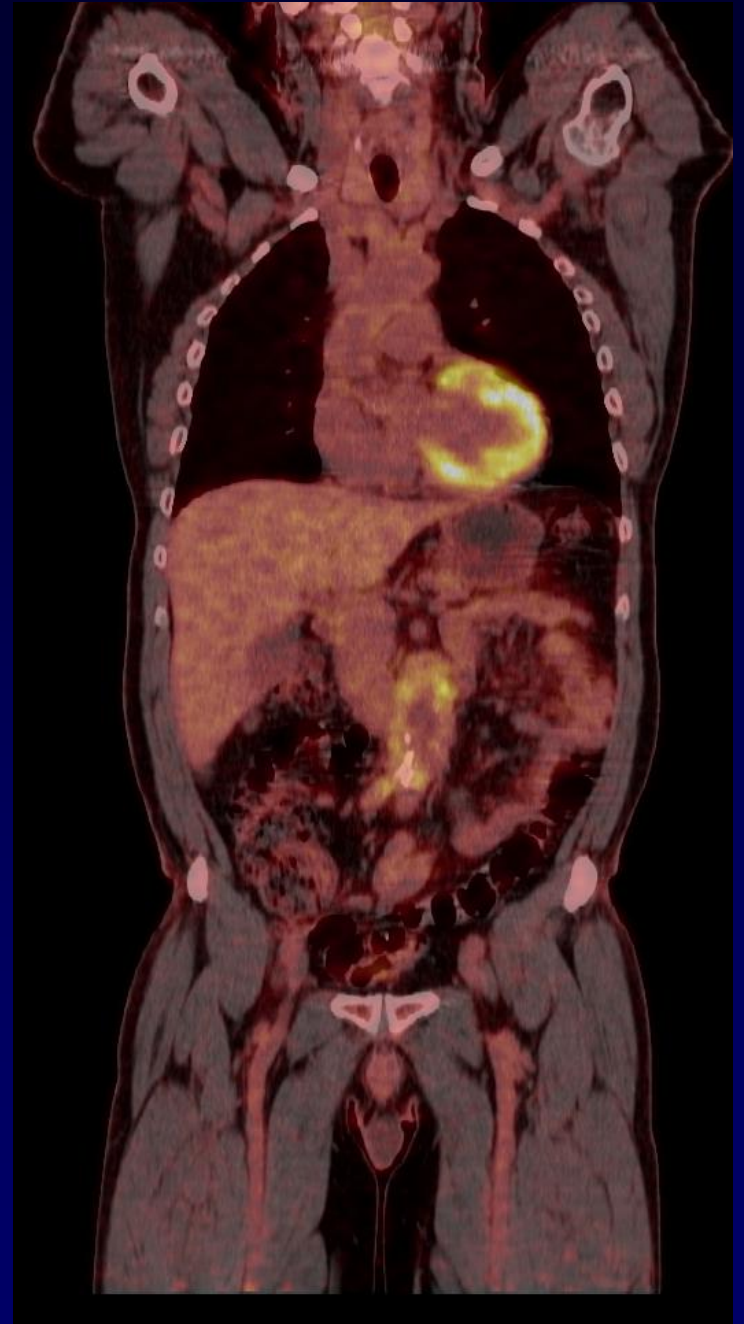

Diagnostic ?





DIAGNOSTIC :

Fibrose Rétro –Péritonéale

Associée à « fibrose Médiastino –hilaire »

**Syndrome ERDHEIM –CHESTER ?
(HISTIOCYTOSE)**

**(manque les reins « chevelus »
et scinti os normale ...)**